

A Prospective Evaluation of Entrainment Mapping as an Adjunct to New Generations High-Density Activation Mapping Systems of Left Atrial Tachycardias

Short title: Added value of entrainment in complex left ATs

Teresa Strisciuglio, MD^{1,2}, Nele Vandersickele, PhD³, Giuseppe Lorenzo, MSc⁴, Enid Van Nieuwenhuysse, MSc³, Milad El Haddad, MSc, PhD¹, Jan De Pooter, MD, PhD^{1,5}, Maria Kyriakopoulou, MD¹, Alexandre Almorad, MD¹, Michelle Lycke MSc PhD¹, Yves Vandekerckhove, MD¹, René Tavernier, MD, PhD¹, Mattias Duytschaever, MD, PhD^{1,5} and Sebastien Knecht, MD, PhD¹

¹ Department of Cardiology, Sint-Jan Hospital, Bruges, Belgium

² Department of Advanced Biomedical Sciences, University of Naples Federico II, Italy

³ Department of Physics and Astronomy, Ghent University, Ghent, Belgium

⁴ Biosense Webster Inc, California, USA

⁵ Ghent University Hospital, Heart Center, Ghent, Belgium

Address for correspondence:

Dr Sebastien Knecht, Sint-Jan Hospital, Department of Cardiology, 8000 Bruges, Belgium
sebastien.knecht@azsintjan.be

Disclosures: Mattias Duytschaever and Milad El Haddad are consultants for Biosense-Webster Inc. Giuseppe Lorenzo is an employee of Biosense-Webster Inc. The remaining authors have nothing to disclose.

Word count: 4065

27 **Abstract**

28
29 Background. Identification of atrial tachycardia (AT) mechanism remains challenging.

30 Objective. We sought to investigate the added value of entrainment manoeuvres (EM) when
31 using new high-density activation mapping (HDAM) technologies for the identification of
32 complex left atrial tachycardias (AT).

33 Methods. Thirty-six consecutive complex ATs occurring after ablation of persistent AF were
34 prospectively analysed. The AT mechanism was diagnosed in two steps by two experts: 1)
35 based on HDAM only (Coherent, CARTO Biosense Webster) and 2) with additional analysis
36 from EM.

37 Results. EM resulted in AF in one patient, which was excluded from the analysis. Ten of 11
38 single loop macro-reentry identified by HDAM were confirmed by EM. Only 4 of the 14 double
39 loop macro-reentries identified by HDAM were confirmed by EM (in 10 patients, EM
40 unmasked a passive activation of one of the visual circuits). One sole micro-reentry circuit
41 identified by HDAM was confirmed by EM. A combination of macro- and micro-reentry
42 circuits was visualized in three ATs using HDAM. However, EM revealed a passive activation
43 of the visual macro-reentrant loop in 2 of these 3 cases. By using HDAM in 6 out of 35 ATs
44 (17%), no univocal mechanism could be identified whereas EM finally enabled the diagnosis
45 of five micro-reentry circuits and one macro-reentrant AT. All of the diagnoses made from EM
46 on top of HDAM were confirmed by ablation.

47 Conclusion. Entrainment manoeuvres are still useful during mapping of complex left atrial
48 tachycardia, mostly to differentiate active from passive macro-reentrant loops and to
49 demonstrate micro-reentry circuits.

50

51 **Keywords:** Atrial tachycardia, Entrainment, Local activation time, High-density activation
52 mapping, Catheter ablation

Introduction

Complex left atrial tachycardia (AT) are frequent after ablation of persistent AF^{1,2}. New generation activation mapping systems, sometimes using multi-electrode mapping catheters and automatic annotation of local activation time (LAT), have shown promising results^{3,4}. Recently, a novel mapping algorithm (Coherent, CARTO Biosense Webster) has been demonstrated to have higher accuracy in identifying complex scar-related macro-reentrant circuits, as it integrates information about conduction velocities⁵. In recent studies, authors did not systematically use entrainment manoeuvres to confirm the diagnosis^{6,7}. Nonetheless, in case of very diseased left atrium (LA) (spontaneously or after extensive ablation), the interpretation of these high-density activation maps (HDAM) can remain challenging.

On the other hand, even when using new generation HDAM technologies, entrainment mapping (EM) has still shown its usefulness during complex right AT, mostly to discriminate active and bystander circuits⁸. However, the exact added value of EM has not yet been investigated yet during complex left AT.

In this prospective single centre study, we sought to investigate whether EM is valuable even when the newest technologies for the identification of complex left ATs after persistent AF ablation are being used.

Methods

Study population

From March 2018 to February 2019, patients undergoing catheter ablation for left AT were prospectively included in the study, only if previous persistent AF ablation procedures were considered as “complex”. The previous ablation procedures were considered as complex if, in addition to pulmonary vein isolation, a set of two ablation lines (roof, mitral isthmus)⁹ and additional substrate ablation (CFAE ablation) had been performed during the first

procedure. Patients' informed consent and a detailed case-report form of the procedure were collected in a local database. The study is in accordance with the Declaration of Helsinki and has been approved by the local Ethical Committee.

Study design

AT maps were prospectively analysed by two expert electrophysiologists during the ablation procedure. For each AT, they were asked to make a diagnosis of the mechanism following a two-steps procedure: 1) firstly by looking at the HDAM (blinded to EM results) and with electrogram (EGM) analysis and then secondly 2) with additional analysis from EM added on the HDAM. For the two steps, they had to reach a consensus on the AT mechanism and its precise location/circuit. The diagnosis was considered correct if the ablation led to AT termination (to sinus rhythm or to another AT as suggested by a different cycle length/activation pattern).

AT mechanism definitions

Macro-reentries were defined as roof dependent circuits when turning around the right pulmonary veins (RPV) or left pulmonary veins (LPV), or perimitral when turning around the mitral annulus. A double loop AT was defined as two simultaneous macro-reentry circuits with a common isthmus.

AT was defined as a micro-reentry circuit in the case of centrifugal activation from one atrial segment with at least 75% of the AT cycle length within the earliest region ¹⁰.

Procedure

All procedures were performed by four different operators, under general anaesthesia, and under direct anticoagulants (last dose ≤ 24 hrs before procedure) or uninterrupted warfarin.

Antiarrhythmic drugs were withdrawn 24 hrs before the procedure. No antiarrhythmic medication was administered during the procedure. An oesophageal temperature monitoring probe (SensiTherm™, St. Jude Medical Inc., Abbott, Chicago, IL, USA) was placed at the discretion of the operator. Intravenous heparin was administered after femoral vein access to achieve an activated clotting time >350 sec. A decapolar coronary sinus (CS) catheter was introduced via the right femoral vein, and a double trans-septal puncture was performed with conventional long sheaths (SL0, St. JudeMedical Inc., Abbott, Chicago, IL, USA). A multi-electrode mapping catheter (PENTARAY®, Biosense Webster Inc., Irvine, CA, USA) and an open-tip irrigated radiofrequency (RF) catheter (8 Fr) with tip-integrated contact force (CF) sensor (Thermocool SmartTouch®, Biosense-Webster Inc., Irvine, CA, USA) were positioned in the LA. Then, calibration of the CF catheter, respiratory gating, and acquisition of 3D geometry of the LA (Carto System, Biosense Webster Inc., Irvine, CA, USA) were performed.

High Density Activation mapping

The Coherent module (CARTO®, Biosense Webster Inc., Irvine, CA, USA) has been previously described⁵. Basically, the new algorithm takes into account three descriptors, i.e. LAT value, conduction vector, and the probability of non-conductivity, that are used to generate an integrative activation map displayed as a vector map. This algorithm then identifies the optimal conduction mechanism, considering physiological barriers manifested by scar and double potentials. Colouring is based on the best fit solution of all LAT values of the map identifying the conduction mechanism.

127 *Entrainment mapping*

128 Entrainment was performed at predefined LA sites around both pulmonary vein (PV)
129 circles and the mitral annulus, as well as at sites located in proximity to the observed circuits,
130 at a cycle length of 10 ms less than the tachycardia cycle length (TCL). A post-pacing interval
131 (PPI), measured from the stimulation artefact to the return atrial EGM on the pacing catheter
132 and not exceeding the tachycardia TCL by more than 30 ms in three opposite atrial locations
133 corroborated the diagnosis of macro-reentry. A colour code was used to illustrate the PPI
134 results: a green point corresponded to a PPI-TCL < 30 ms, a yellow point to a PPI-TCL
135 between 30 and 50 ms and a black point to a PPI-TCL > 50 ms.

136 If PPI-TCL was unexpectedly long based upon the diagnosis from the HDAM, the
137 entrainment manoeuvre was repeated to ensure correct capture, after having checked the
138 TCL and activation pattern in order to exclude any changes in the AT mechanism.

139

140 *Radiofrequency Ablation*

141 RF ablation (20- 40 Watts, 30 cc irrigation rate) was performed depending on the AT
142 mechanism and the ablation lines that had previously been performed. In the case of a micro-
143 reentry circuit, ablation was focused mostly on the earliest area where local electrogram filled
144 >75% of the TCL. The diagnosis of the AT mechanism was considered correct if the AT
145 terminated during radiofrequency ablation (to sinus rhythm or to another AT). In every
146 patient, the operators aimed to reach the non-inducibility of any AT at the end of the
147 procedure.

148

149 *Statistical analysis*

150 Continuous variables are presented as mean±SD, or median with interquartile range
151 (IQR). Categorical variables are presented as percentages (%) and counts. Two-group

comparisons of continuous variables were performed by Student's t-tests if normally distributed or with Wilcoxon Rank-Sum tests if the normality assumption was violated according to Shapiro-Wilk tests. Two-tailed p-values <0.05 were considered to indicate statistical significance. Statistical analyses were performed using SPSS 25.0 (IBM, Armonk, New York, USA).

Results

Study population and procedural characteristics

Sixty-one consecutive patients underwent AT ablation during the index period. Thirty-six out of 72 AT in 32 patients fulfilled complex AT criteria as mentioned above. In one patient, EM resulted in AF after HDAM. In this patient, a direct current cardioversion (DCCV) was carried out, however an AT could not be induced anymore and the patient was excluded.

Clinical characteristics of the remaining 31 patients (35 ATs) are shown in Table 1. The majority of patients (63%) were male with a mean age of 69 ± 11 years and a mean CHA₂DS₂VASc of 2 ± 1 . The median number of previous ablations was 1 (IQR 1-2).

There was a median of 1031 points (IQR 830 – 1625) per map and a mean number of 8 ± 4 pacing sites during EM.

Accuracy of HDAM and added value of EM

Macro-reentries (single or double loop)

Eleven single loop macro-reentries were identified by HDAM (31%): seven roof circuits (four around RPVs and three around LPVs), and four perimitral circuits (figure 1 and 2). EM confirmed the mechanism and the circuit in all cases except for one AT where EM

enabled the diagnosis of a perimitral circuit with a breakthrough at the left atrial appendage (LAA) base through the vein of Marshall, whereas analysis of HDAM misclassified it as a roof circuit around LPVs. In total, HDAM established a correct diagnosis in 10 out of 11 (91%) maps showing single loop macro-reentry.

Fourteen double loop ATs were identified by HDAM (40%): three roof dependent macro-reentrant ATs with two simultaneous circuits around both right and left PVs, and 11 simultaneous perimitral and roof circuits (four around RPVs and seven around LPVs). With EM, only 4 out of 14 double loop ATs (28.5%) were confirmed, while in the other 10 cases, EM unmasked a passive activation of one visual circuit (figure 3 and 4). For these 10 ATs with a passive activation of a visual circuit, the final diagnosis was thus single loop macro-reentries: five roof circuits (three around the RPVs and two around the left PVs) and five perimitral circuits.

Micro-reentry circuits

One sole micro-reentry circuit (located at the anterior LA wall) was identified by HDAM (3%) and then confirmed by EM.

Combination of macro- and micro-reentry circuits

HDAM showed a combination of a macro- and micro-reentry circuits in three ATs (9%): two perimitral circuits in combination with an anterior micro-reentry, and one roof circuit around RPVs in combination with a posterior micro-reentry.

In the first two cases, EM revealed a passive activation of the visual perimitral circuit while the anterior micro-reentry circuit was confirmed. Ablation of the anterior micro-reentry resulted in sinus rhythm restoration.

201 In the third case, EM confirmed that both macro- and micro-reentry circuits were
 202 active.

203

204 *No diagnosis possible from troubleshooting HDAM*

205 In the remaining 6 out of 35 ATs (17%), it was not possible to depict at least one
 206 univocal AT mechanism using HDAM alone. In these cases, EM finally enabled the diagnosis of
 207 five micro-reentry circuits (two located at the anterior wall, one at the septum, one at the roof
 208 and one at the base of the appendage) (figure 5) and one roof dependant macro-reentrant AT
 209 turning around LPVs.

210

211 AT final characteristics as confirmed by ablation

212 AT characteristics are summarized in Table 2.

213 The median AT TCL was 275 ms (IQR 240-320). Ablation converted AT to sinus rhythm
 214 in 23 patients (66%) and to another AT in 12 (34%) cases. EM on top of HDAM enabled the
 215 correct AT diagnosis (location and circuit) in all cases, as confirmed by ablation (figure 1).

216 There were finally 22 single loop macro-reentries (63%) (figure 2): 10 perimitral
 217 circuits (four counter-clockwise and five clockwise) for which a mitral line was conducted;
 218 and 12 roof dependant circuits for which a roof line was performed [(seven around RPVs
 219 (four counter-clockwise and three clockwise) and five around LPVs (two counter-clockwise
 220 and three clockwise)]. In 5 out of 10 patients with a putative double loop at HDAM but not
 221 confirmed by EM, ablation was performed at a common isthmus (mitral line or roof line),
 222 which resulted in sinus rhythm restoration in all cases. In the remaining five patients, ablation
 223 of the active circuit resulted in AT transformation to the initially passive loop in three patients
 224 and in sinus rhythm restoration in two patients.

225

Four double loop macro-reentries (11%) were diagnosed: one double roof circuit around RPVs and LPVs for which ablation at the roof was performed, and three simultaneous perimitral and roof circuits (two around LPVs and one around RPVs) for which ablation was first performed at the roof line and then at the mitral line.

Eight micro-reentry circuits (23%) were diagnosed: five located at the anterior wall, one at the septum, one at the roof and one at the base of the appendage.

In one case (3%), there was a combination of one macro-reentry around RPVs and one micro-reentry around a posterior scar area.

234

235

236 **Discussion**

237

This study shows the importance of EM for accurate identification of complex left atrial tachycardias occurring after persistent AF ablation, on top of HDAM. This was mostly true for micro-reentry circuits, which were not adequately depicted by HDAM and for differentiating active from passive macro-reentries in the case of double loop AT.

242

243 New generation activation mapping: pro's and con's

Accurate activation mapping is crucial to understand AT mechanism and location. There has been a lot of evolution concerning the different algorithms and systems, with improving results. The Rhythmia® system (Boston Scientific, Natick, MA, USA) has been shown to increase mapping accuracy and to correctly identify the critical isthmus of ATs, particularly in very diseased atria with low voltage and slow conducting area^{11,6,12}. The Coherent® mapping algorithm (Biosense Webster Inc, Irvine, CA, USA) has also been associated with promising results as it enabled accurate identification of the AT mechanism in >90% of cases as compared to 66.7% using standard algorithm in a recent study⁵.

251

252 However, despite these latest improvements, limitations of HDAM persist in the cases
 253 of complex AT⁶. Indeed, automatic EGM annotations are sometimes inadequate in the case of
 254 low voltage fractionated multicomponent electrograms. Another potential limitation of HDAM
 255 is that it is sometimes impossible to discriminate active from passive activation particularly in
 256 the case of an activation pattern filling the AT cycle length. Finally, the mapping window is
 257 arbitrarily defined and may miss focal mechanisms.

258 Our study highlighted these problems encountered during HDAM alone. First of all,
 259 “false” double loop macro-reentrant ATs were frequently visualized with HDAM; however
 260 they were only confirmed by EM in few cases. Secondly, the performance of HDAM for
 261 diagnosing micro-reentrant ATs was poor. This was mostly due to the problems encountered
 262 by the system to correctly annotate multicomponent and long duration fractionated EGMs in
 263 micro-reentrant ATs as well as to correctly represent a very small micro-reentry circuit with
 264 colour coding. Furthermore, micro-reentry circuits often generate passive activations around
 265 the atrium, which can mimic larger macro-reentrant ATs and render difficult diagnosing.

266

267 How to overcome limitations of standard activation mapping in complex substrates and the role 268 of EM

269 EM is a pivotal electrophysiological technique to identify arrhythmia mechanisms as
 270 well as to define components of the reentrant circuit^{13,14}. In a previous study, EM has been
 271 integrated in 3D colour coded entrainment maps, without added activation mapping¹⁵. Using
 272 this strategy in 39 ATs, authors were able to visualize the complete macro-reentrant circuit
 273 and to apply strategic linear lesions instead of targeting the slow conduction area, resulting in
 274 100% procedural success and long-term freedom from recurrence in 88%.

275 However, entrainment mapping alone has limitations: 1) EM can change or terminate
 276 the arrhythmia¹⁶, 2) in low voltage regions, capture is not always possible and sometimes it

277 may be difficult to identify the narrow isthmus as well as delineate complex circuits in
278 patients with abnormal atrial anatomy and regions of scar, 3) decremental conduction during
279 pacing may increase the post-pacing intervals, leading to misclassify a point as far from the
280 circuit ¹⁷.

281 Therefore, EM is mostly used on top of activation mapping to confirm or reject a
282 potential diagnosis. Nonetheless, in the present study, EM altered AT in only 1 out of 36 cases
283 (3%). As already shown by a previous study, this evidences the relative safety of entrainment
284 manoeuvres when performed correctly¹⁶.

285 The combination of standard activation mapping with EM has been already associated
286 with good results^{11,1} but it was never really tested using next generation HDAM systems in the
287 LA. In the RA, a study by Pathik et al. on right atrial ATs clarified that HDAM often shows
288 visual reentrant circuits that are only bystanders and not part of the circuit and entrainment
289 remains therefore central in confirming the active components of the atrial macro-reentrant
290 circuits⁸.

291

292

293 Clinical implications

294 Despite the recent improvement of HDAM technologies, we are still far from achieving
295 the correct diagnosis in all cases with this technology, especially in complex left ATs after
296 persistent atrial fibrillation ablation. Therefore, EM still represents a crucial additional tool to
297 increase the diagnostic accuracy. HDAM is reliable in identifying single loop macro-reentrant
298 circuits, but often shows double loop AT and in this case, EM will help in differentiating a
299 passive from an active activation of one of both loops. In the case of a passive visual circuit,
300 ablation of the active AT results in AT transformation to the initial passive circuit in a
301 significant amount of patients, suggesting that ablation of the passive visual circuit in addition

302 to the active one could be of interest; however, this obviously requires confirmation. Finally,
303 EM is also crucial in the diagnostic process of micro-reentry circuits that are often missed by
304 HDAM.

305

306

307 Limitations

308 This study concerns a relatively small cohort of patients and although it was
309 prospective, this was a monocentric study. Furthermore, only one mapping system was used
310 and results could be different with other technologies. Finally, fusion in P-Wave morphology
311 at different pacing rates was not systematically used and this could have led to some errors,
312 even if, in the case of atrial tachycardia, small changes in the P wave morphology are often
313 difficult to evidence.

314

315 **Conclusion**

316 Entrainment manoeuvres are still useful during mapping of complex left atrial
317 tachycardia, mostly to differentiate active from passive macro-reentrant loops and to
318 demonstrate micro-reentry circuits.

319

320

321

322

323

324

325

326

327 **Fundings**

328 Dr Strisciuglio T was supported by the Cardiopath PhD program

329 Dr Kyriakopoulou M has received an ESC training grant from the European Society of
330 Cardiology
331

332 References

- 333 1. Patel AM, d'Avila A, Neuzil P, et al. Atrial tachycardia after ablation of persistent atrial
334 fibrillation: identification of the critical isthmus with a combination of multielectrode
335 activation mapping and targeted entrainment mapping. *Circ Arrhythm Electrophysiol*
336 2008;12:1047-1049
- 337 2. Veenhuyzen GD, Knecht S, O'Neill MD, et al. Atrial tachycardias encountered during and
338 after catheter ablation for atrial fibrillation: Part I: Classification, incidence,
339 management. *PACE - Pacing Clin. Electrophysiol.* 2009;32:393–398.
- 340 3. Afzal MR, Chatta J, Samanta A, et al. Use of contact force sensing technology during
341 radiofrequency ablation reduces recurrence of atrial fibrillation: A systematic review
342 and meta-analysis. *Heart Rhythm Elsevier*; 2015;12:1990–1996.
- 343 4. Anter E, Tschabrunn CM, Josephson ME. High-Resolution Mapping of Scar-Related Atrial
344 Arrhythmias Using Smaller Electrodes with Closer Interelectrode Spacing. *Circ*
345 *Arrhythmia Electrophysiol* 2015;8:537-545
- 346 5. Anter E, Duytschaever M, Shen C, et al. Activation Mapping With Integration of Vector
347 and Velocity Information Improves the Ability to Identify the Mechanism and Location
348 of Complex Scar-Related Atrial Tachycardias. *Circ Arrhythm Electrophysiol*
349 2018;11:e006536
- 350 6. Pathik B, Lee G, Nalliah C, et al. Entrainment and high-density three-dimensional
351 mapping in right atrial macroreentry provide critical complementary information:
352 Entrainment may unmask “visual reentry” as passive. *Heart Rhythm* 2017; 14:1541-
353 1549
- 354 7. Wolf M, El Haddad M, Fedida J, et al. Evaluation of left atrial linear ablation using
355 contiguous and optimized radiofrequency lesions: the ALINE study. *Europace*
356 2018;20:f401-f409

- 357 8. Knecht S, Hocini M, Wright M, et al. Left atrial linear lesions are required for successful
358 treatment of persistent atrial fibrillation. *Eur Heart J* 2008; 29:2359-2366
- 359 9. Takigawa M, Derval N, Frontera A, et al. Revisiting anatomic macroreentrant
360 tachycardia after atrial fibrillation ablation using ultrahigh-resolution mapping:
361 Implications for ablation. *Hear Rhythm* 2018;15:326-333
- 362 10. Lațcu DG, Bun SS, Viera F, et al. Selection of Critical Isthmus in Scar-Related Atrial
363 Tachycardia Using a New Automated Ultrahigh Resolution Mapping System. *Circ*
364 *Arrhythmia Electrophysiol* 2017;10:e004510
- 365 11. Frontera A, Takigawa M, Martin R, et al. Electrogram signature of specific activation
366 patterns: Analysis of atrial tachycardias at high-density endocardial mapping. *Hear*
367 *Rhythm* 2018;15:28-37
- 368 12. Luther V, Sikkell M, Bennett N, et al. Visualizing Localized Reentry with Ultra-High
369 Density Mapping in Iatrogenic Atrial Tachycardia. *Circ Arrhythmia Electrophysiol*
370 2017;10:e004724
- 371 13. Waldo AL. From bedside to bench: Entrainment and other stories. *Hear Rhythm* 2004;
372 1:94-106
- 373 14. Linton NWF, Wilton SB, Scherr D, et al. A practical criterion for the rapid detection of
374 single-loop and double-loop reentry tachycardias. *J Cardiovasc Electrophysiol*
375 2013;24:544–552.
- 376 15. Esato M, Hindricks G, Sommer P, et al. Color-coded three-dimensional entrainment
377 mapping for analysis and treatment of atrial macroreentrant tachycardia. *Hear Rhythm*
378 Heart Rhythm Society; 2009;6:349–358.
- 379 16. Barbhaiya CR, Kumar S, Ng J, et al. Avoiding tachycardia alteration or termination
380 during attempted entrainment mapping of atrial tachycardia related to atrial fibrillation
381 ablation. *Hear Rhythm* 2015;12:32-35

382

- 383 17. Wong KCK, Rajappan K, Bashir Y, Betts TR. Entrainment with long postpacing intervals
384 from within the flutter circuit what is the mechanism? *Circ Arrhythmia Electrophysiol*
385 2012;5:90-93

386

387

388

389

390

391

392

393

394

395

396

397

398

399

400

401

402

403

404

405

406

Figure Legend

Figure 1

Diagnostic flowchart of the ATs' mechanism as suggested by HDAM alone (left column), HDAM and EM (middle column) and as confirmed by ablation (right column)



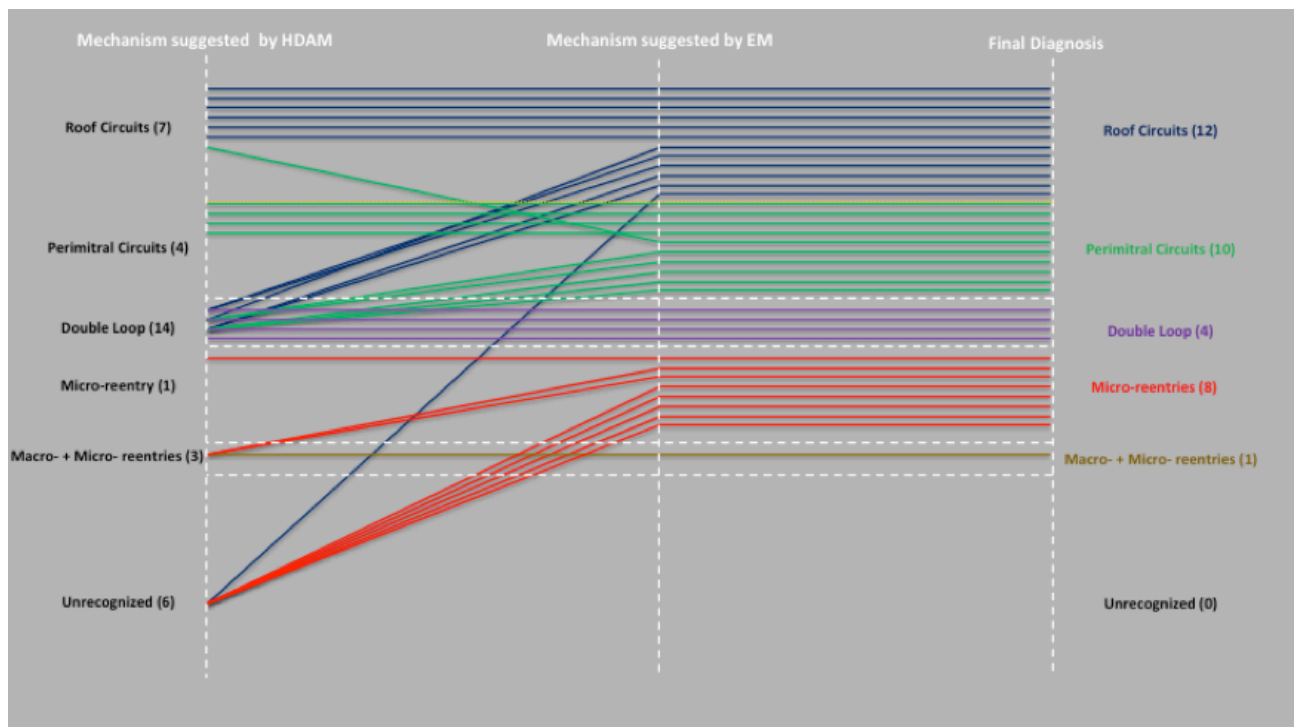

423

424 Figure 2

425 Distributions of ATs mechanisms based on high-density activation mapping (HDAM) and on

426 HDAM + entrainment manoeuvres (EM).

427 DL: double loop; RVs: right veins; LVs: left veins



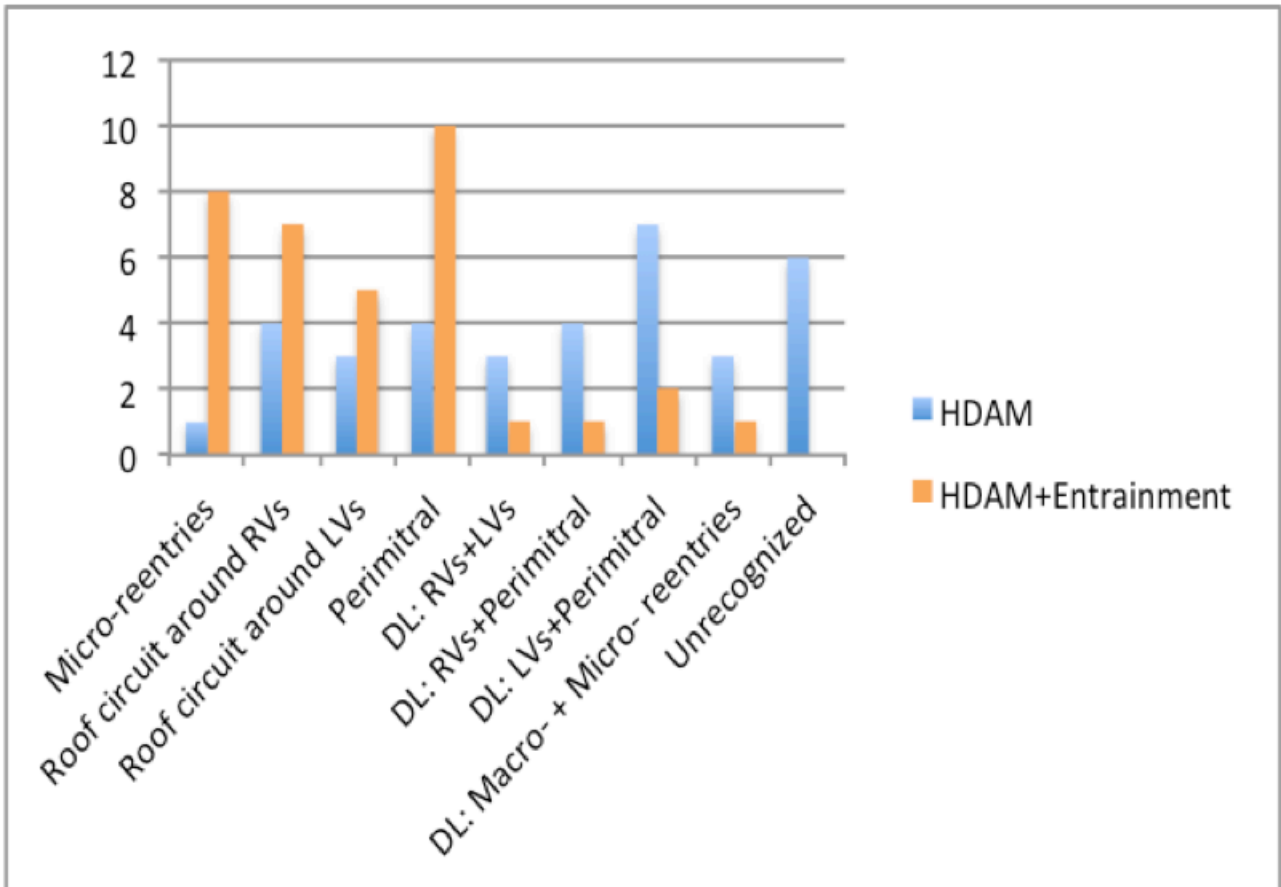

AT Mechanism	HDAM	HDAM+Entrainment
Micro-reentries	1	8
Roof circuit around RVs	4	7
Roof circuit around LVs	3	5
Perimitral	4	10
DL: RVs+LVs	3	1
DL: RVs+Perimitral	4	1
DL: LVs+Perimitral	7	2
DL: Macro- + Micro- reentries	3	1
Unrecognized	6	0

428

429

430

431

432
433
434
435
436
437
438
439
440
441
442
443
444
445
446
447
448
449
450
451
452
453
454
455

Figure 3

In panel A (left: antero-posterior view; right: adapted postero-anterior view), a double loop pattern was suggested by HDAM: one clockwise perimitral circuit and one roof circuit turning counter-clockwise around the left veins (LVs). However, EM showed a long PPI-TCL (black dot) on the roof, which suggested a passive activation around the LVs. Ablation at the mitral isthmus restored sinus rhythm.

In panel B (left: antero-posterior view; right: adapted postero-anterior view), HDAM suggested a double loop pattern: one counter-clockwise perimitral circuit and one roof circuit turning clockwise around LVs. EM confirmed the diagnosis (green dots, perfect PPI-TCL). A roof line was drawn, resulting in a single perimitral pattern with the same AT cycle length. An additional mitral line restored sinus rhythm.



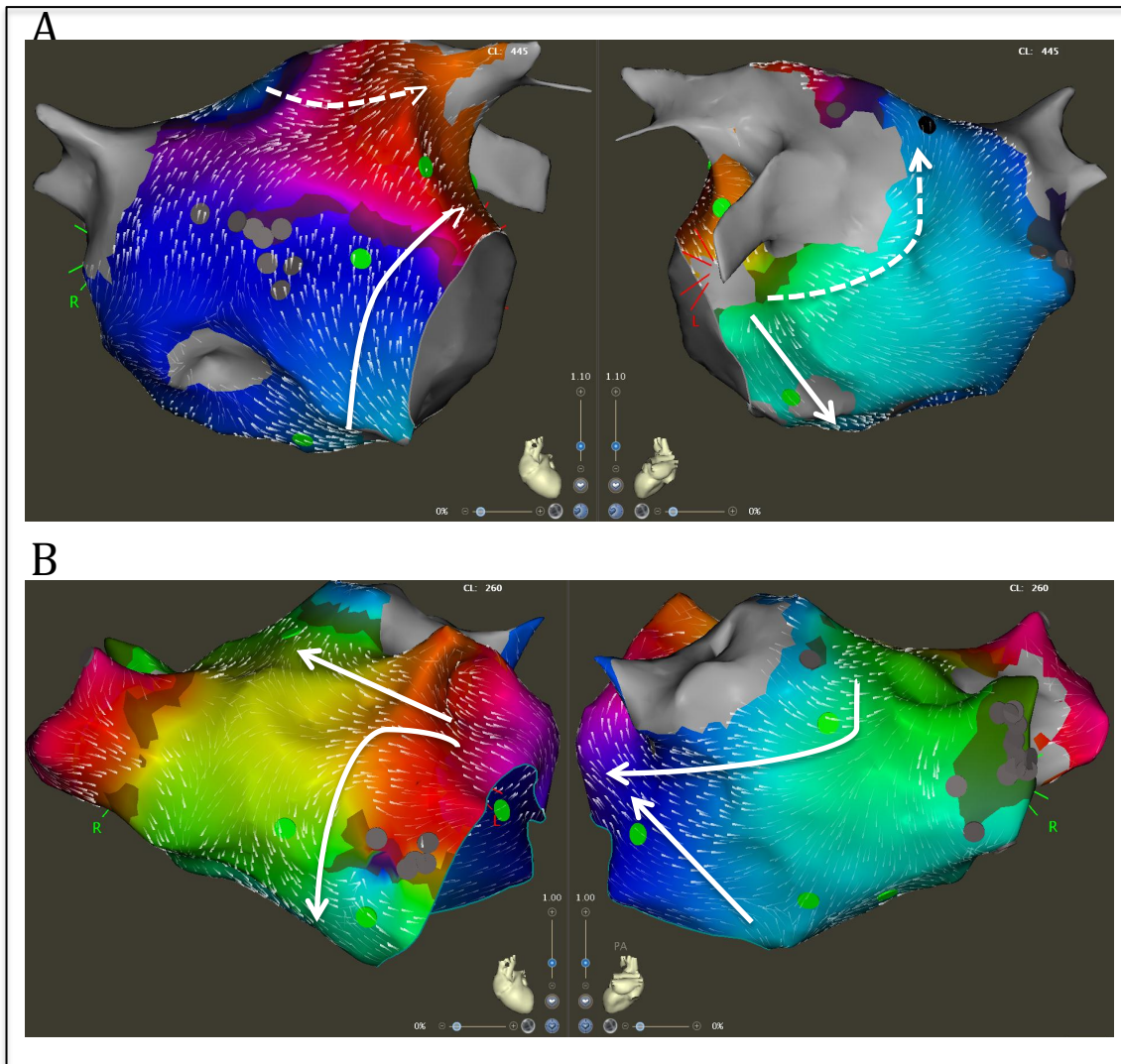

456

457

458

459

460

461

462

463

464

465

466

467 Figure 4

468 Double loop AT. In panel A two circuits, one perimitral and one turning around left veins, are
 469 evident. These macro-reentries suggested by HDAM were confirmed by good PPI (green
 470 points) along the roof and the mitral annulus. The roof line ablation didn't stop or change the
 471 AT cycle length, however, as shown in panel B the PPI at both sides of the line were bad,
 472 whereas before ablation were good. Further ablation at the mitral isthmus stopped the AT.

473

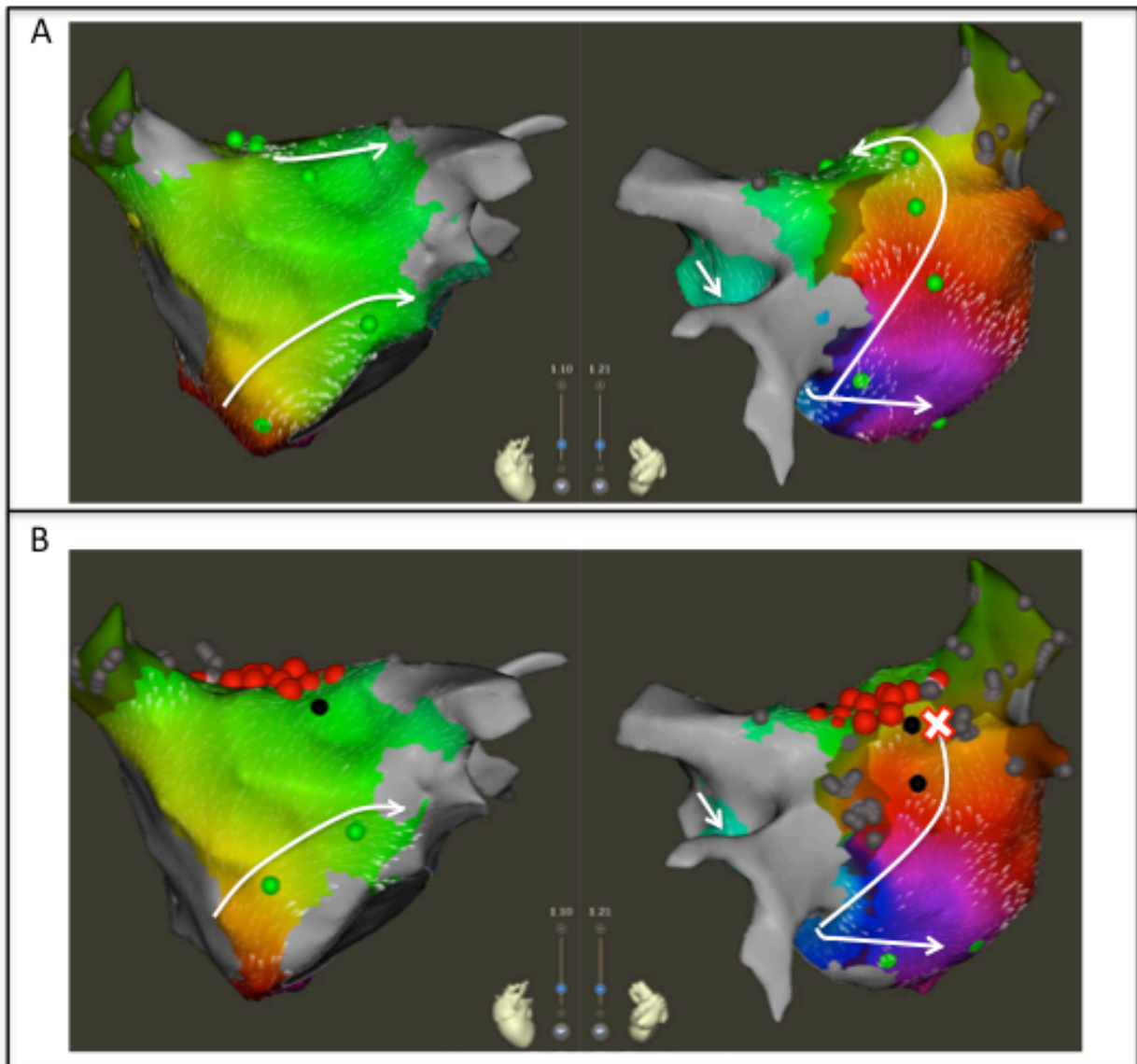

474

475
476
477
478
479
480
481
482
483
484
485
486

Figure 5

HDAM suggested a reentry around scar tissue at the anterior wall (left: antero-posterior view; right: adapted postero-anterior view). A perimitral pattern could also not be excluded (dotted lines). However, PPI-TCL was long all around the supposed anterior reentry and around the mitral annulus (black and yellow dots). EM were surprisingly good at the ridge between the left superior pulmonary vein and left atrial appendage, where a very fractionated EGM covering 79% of the tachycardia cycle length was evidenced (pink dots), confirming the presence of a micro-reentry. Ablation at this spot restored sinus rhythm within one second.



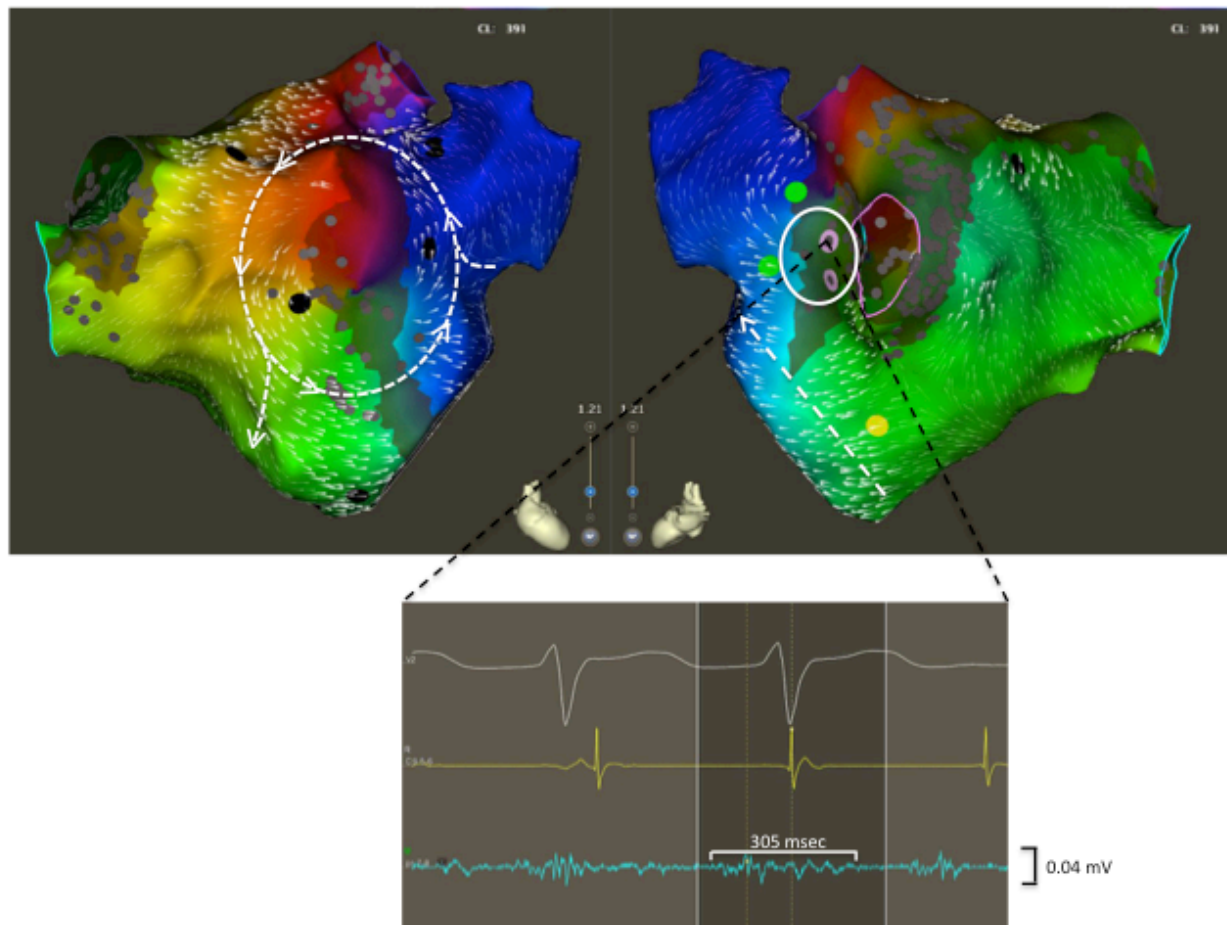

487